



Femme de 83 ans

Dyspnée d'effort pour efforts peu soutenus

EP il y a un an.

Hypothyroïdie post injection d'antibiotiques

Diabète, Dépression.

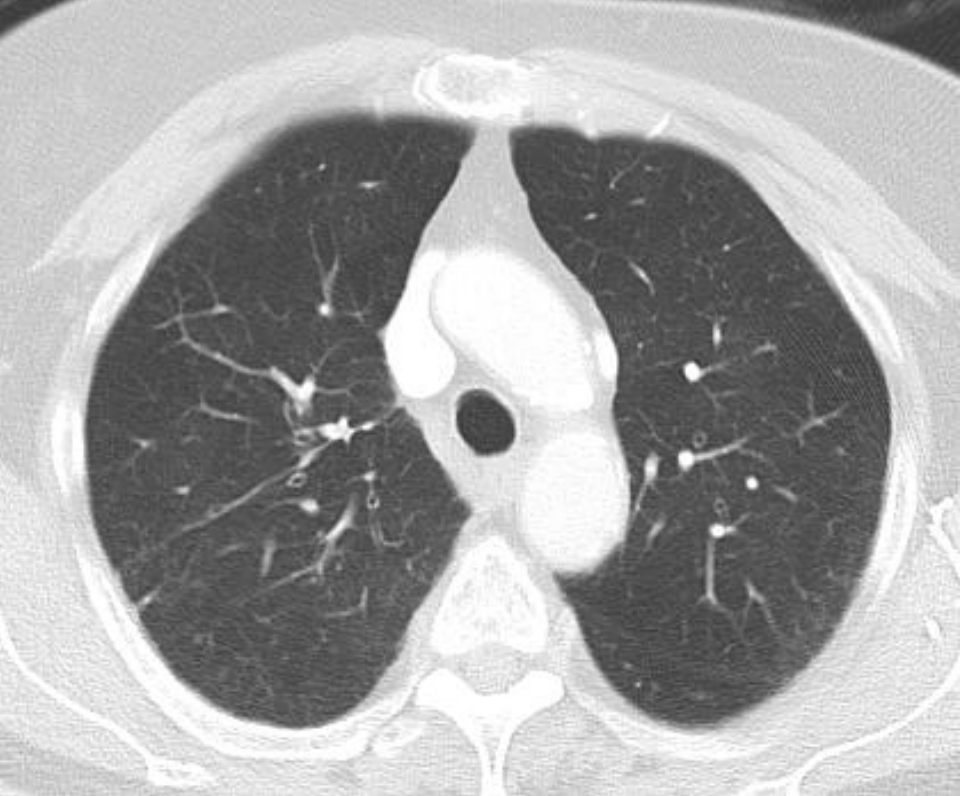

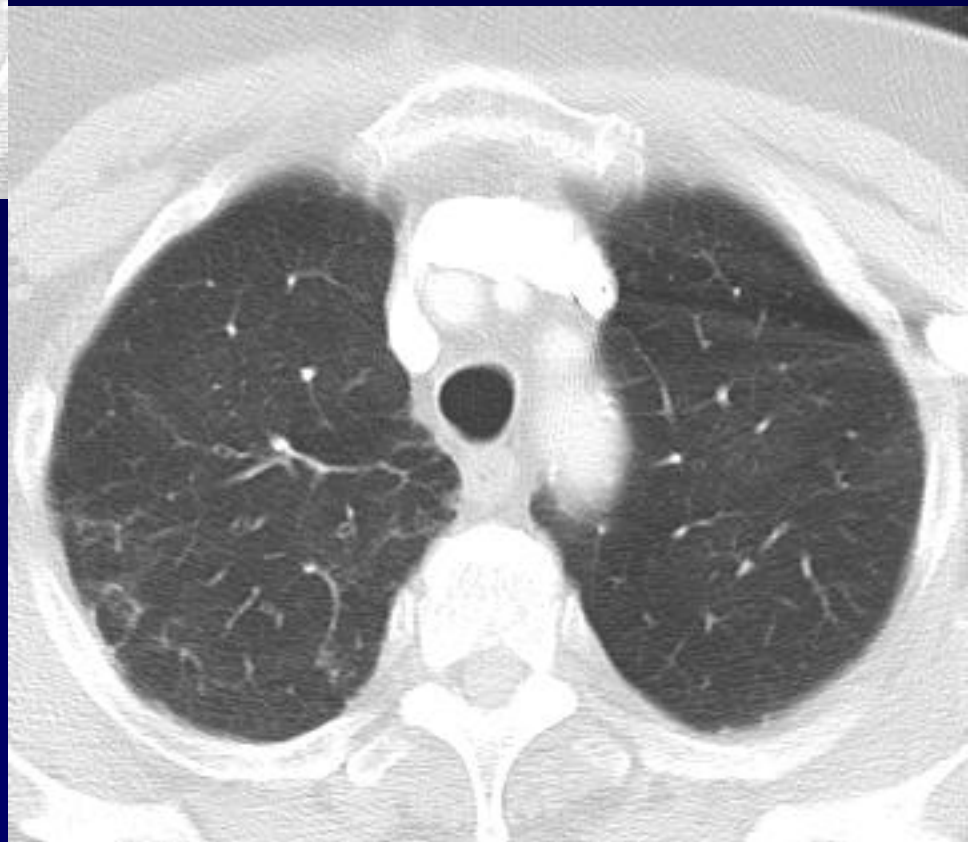

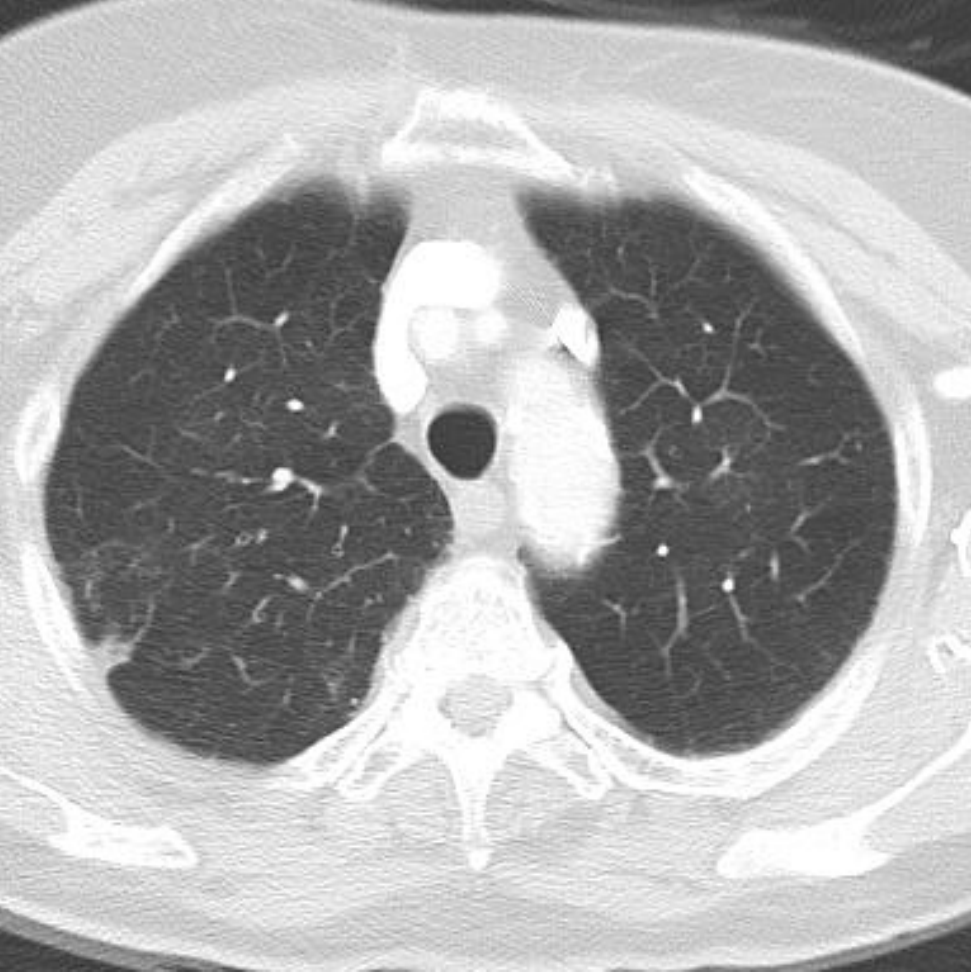

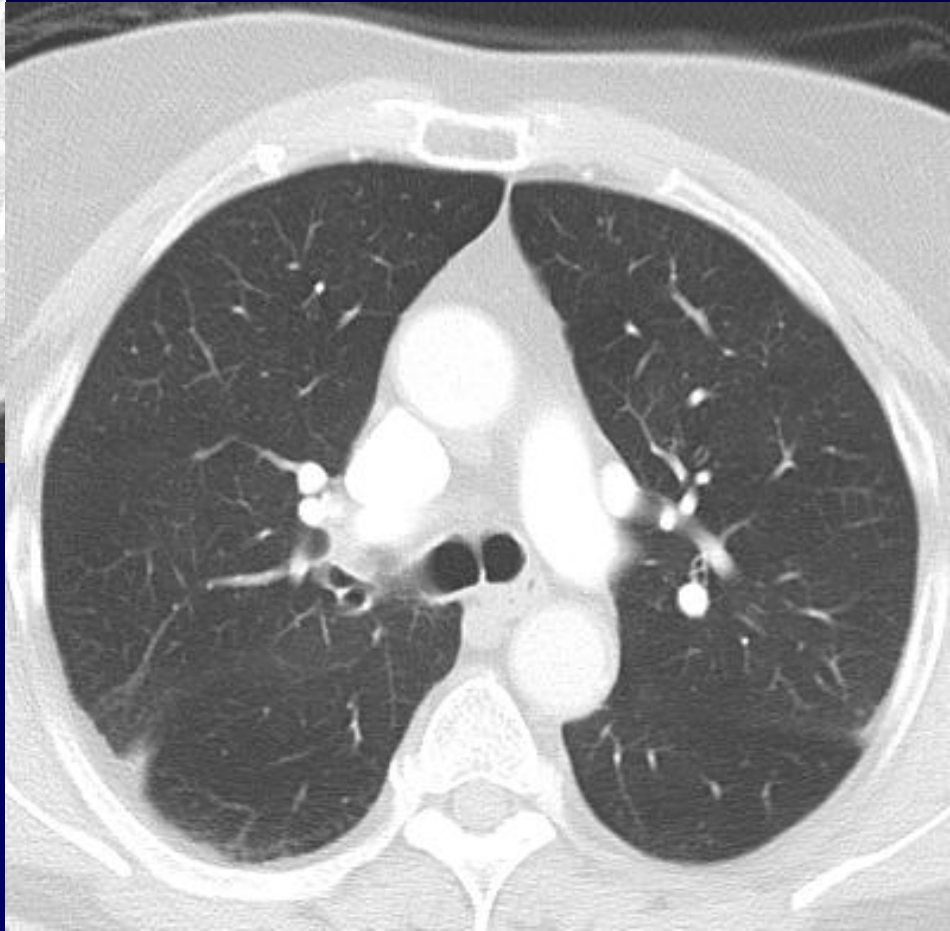

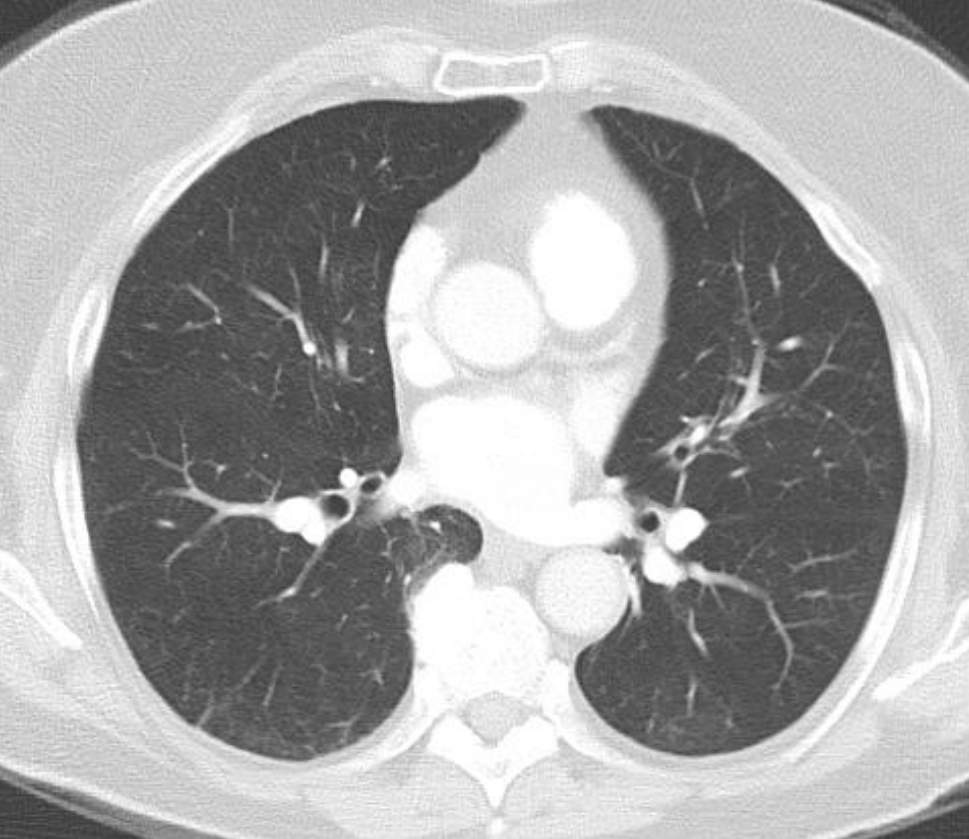

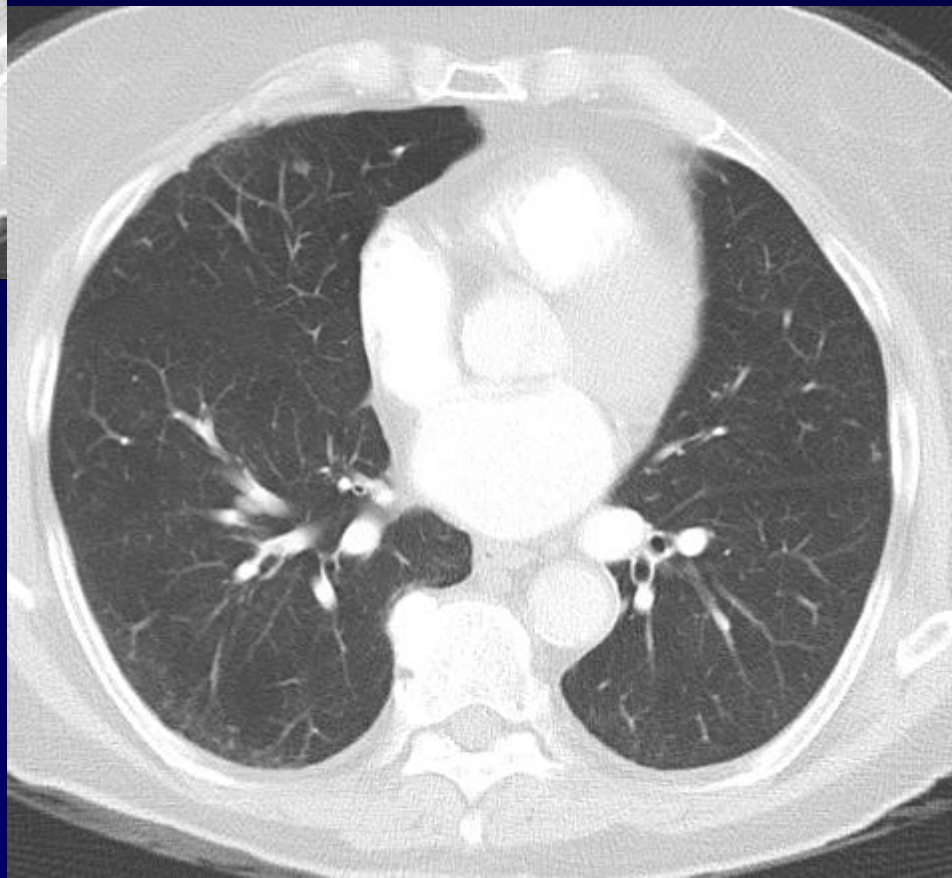

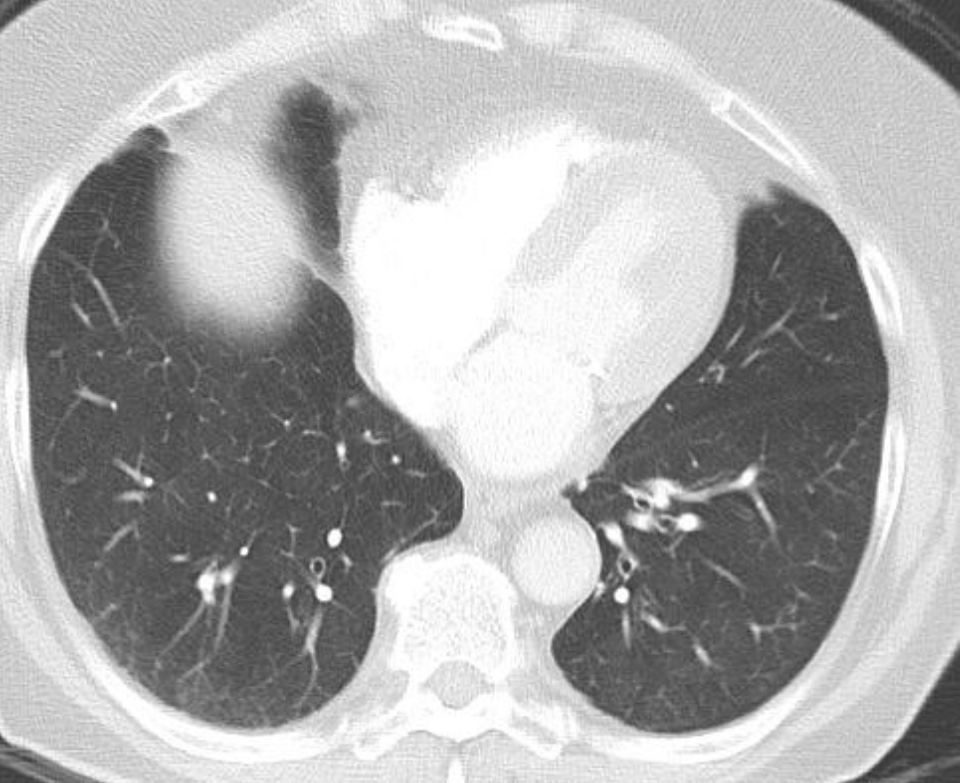

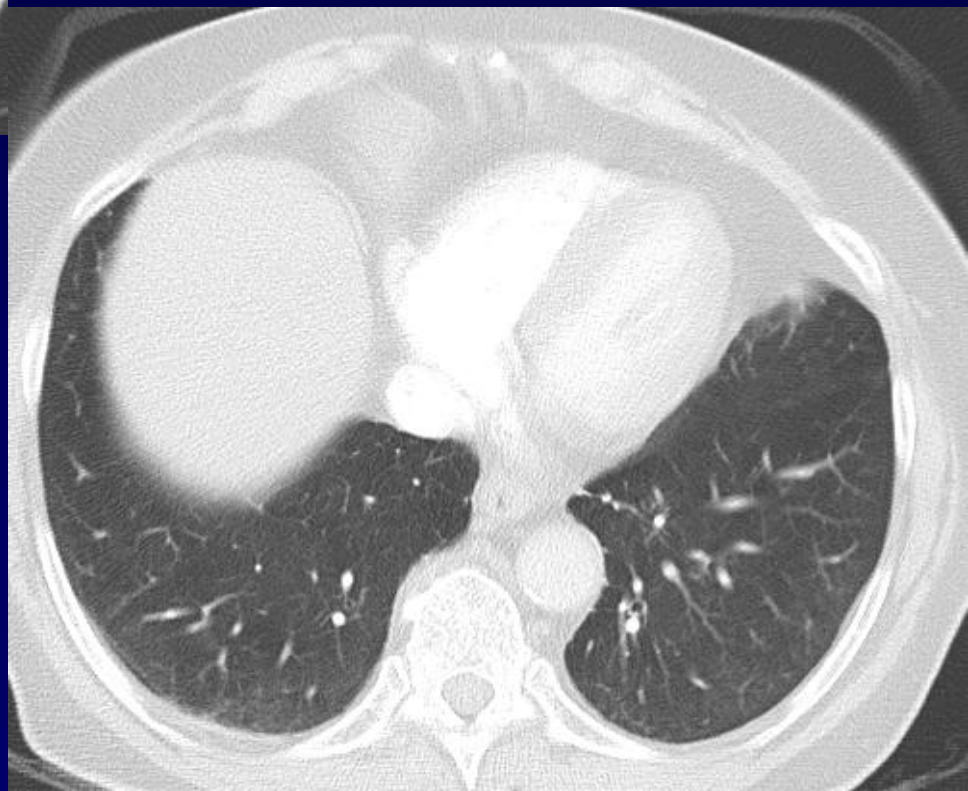

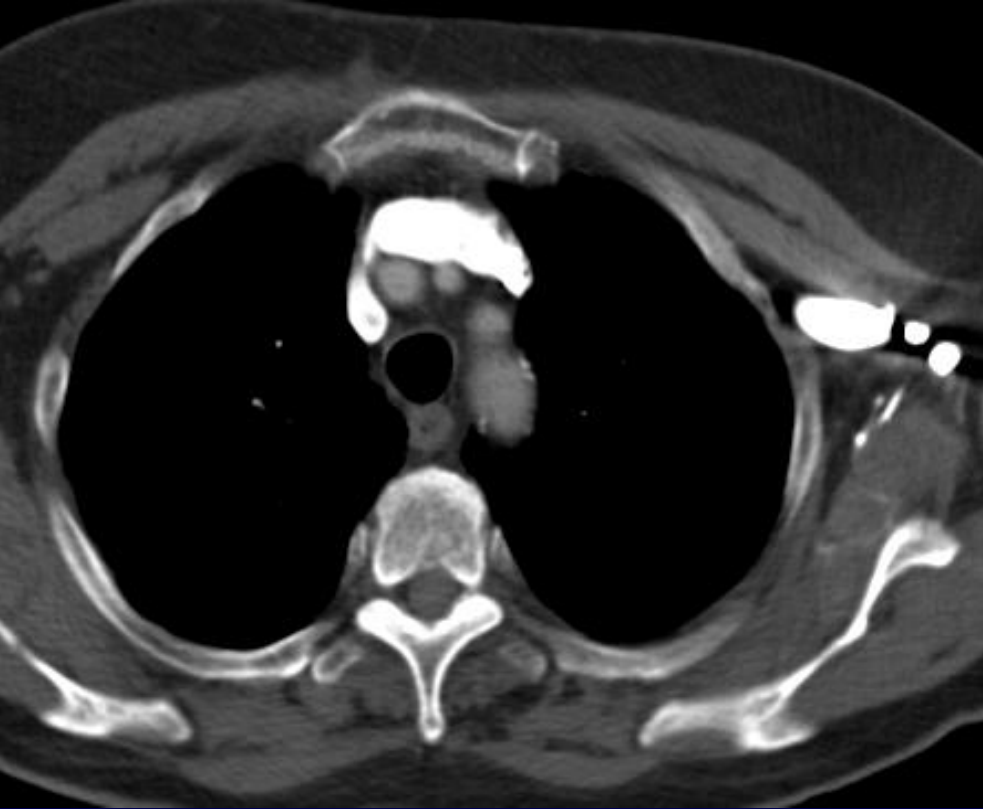

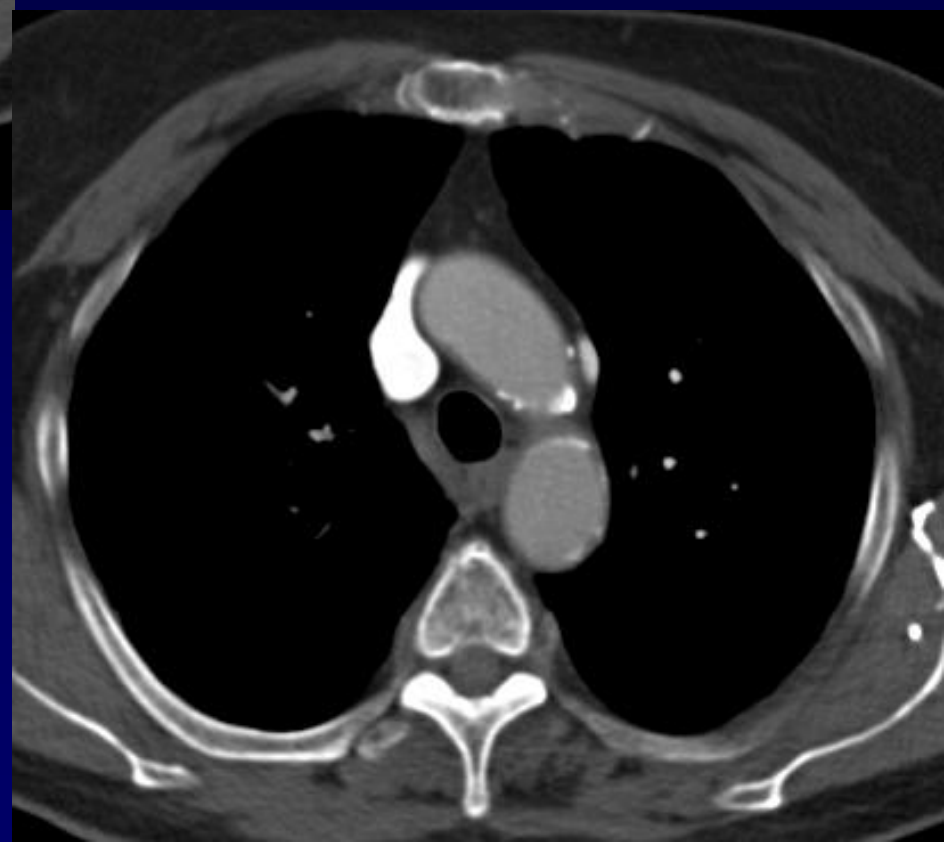

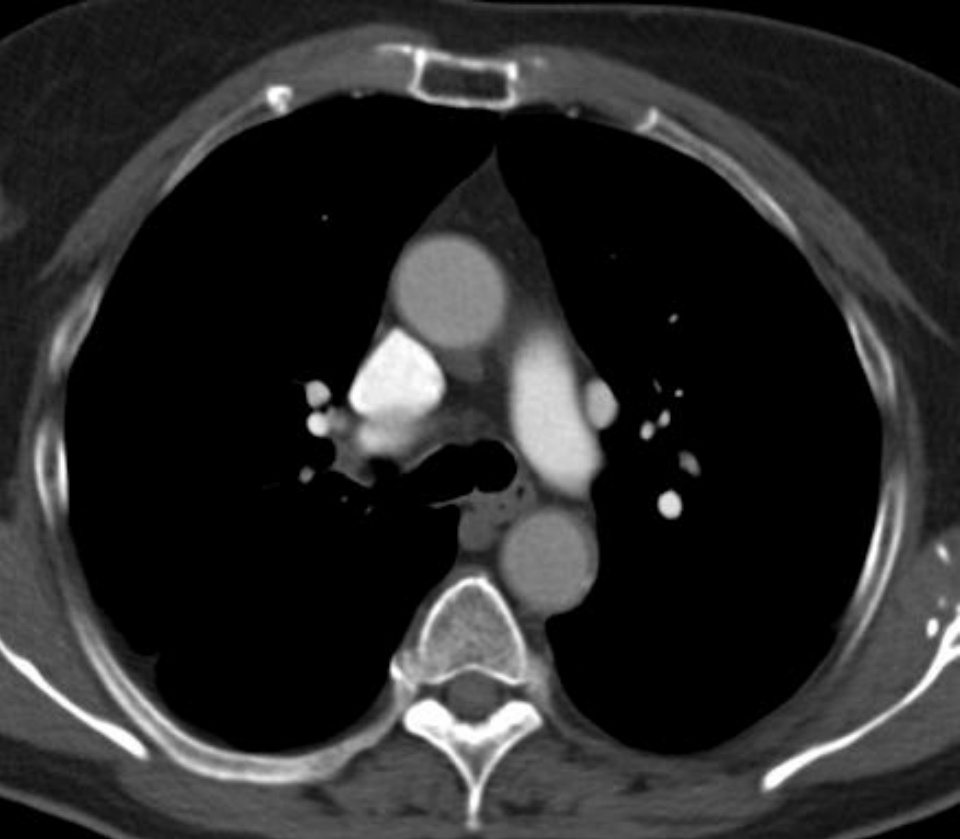

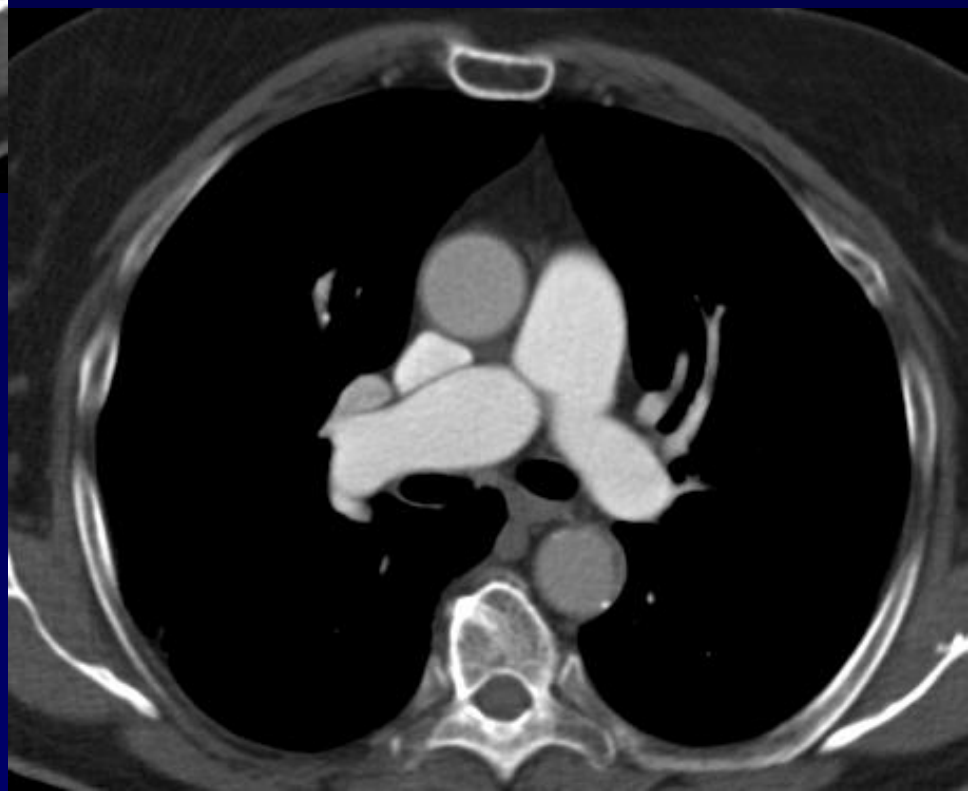

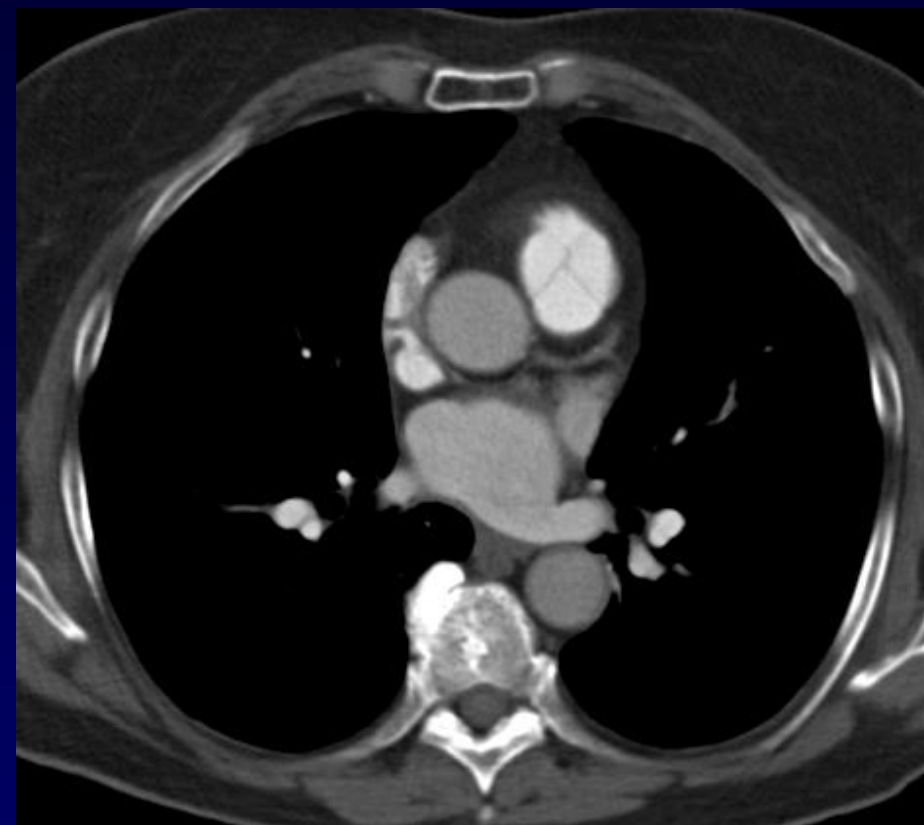

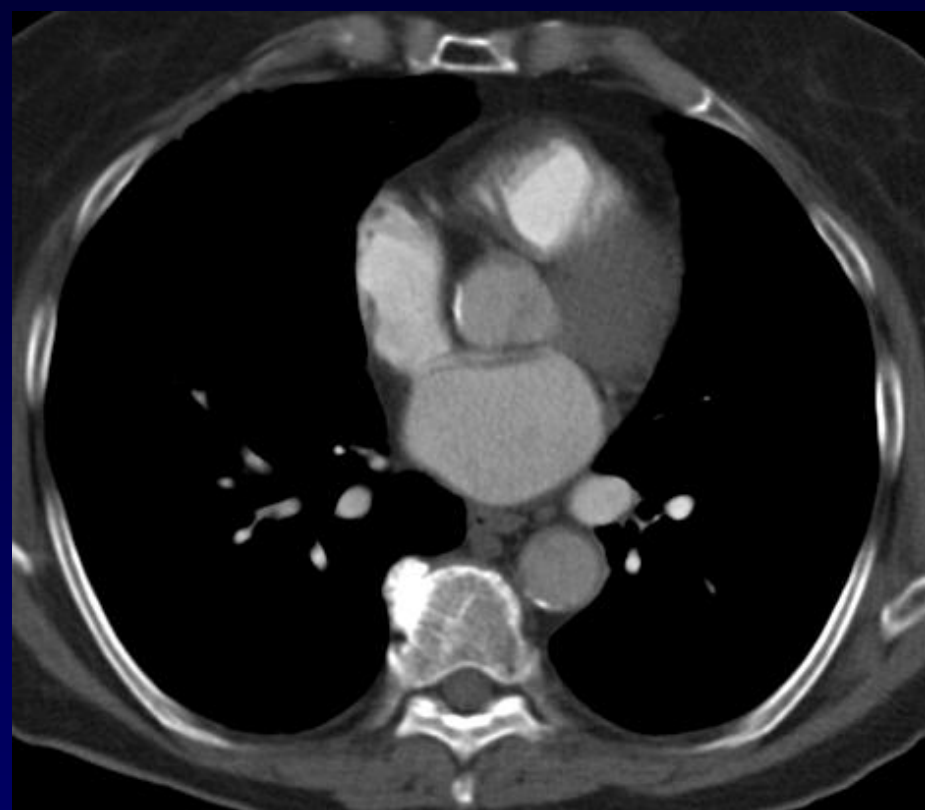

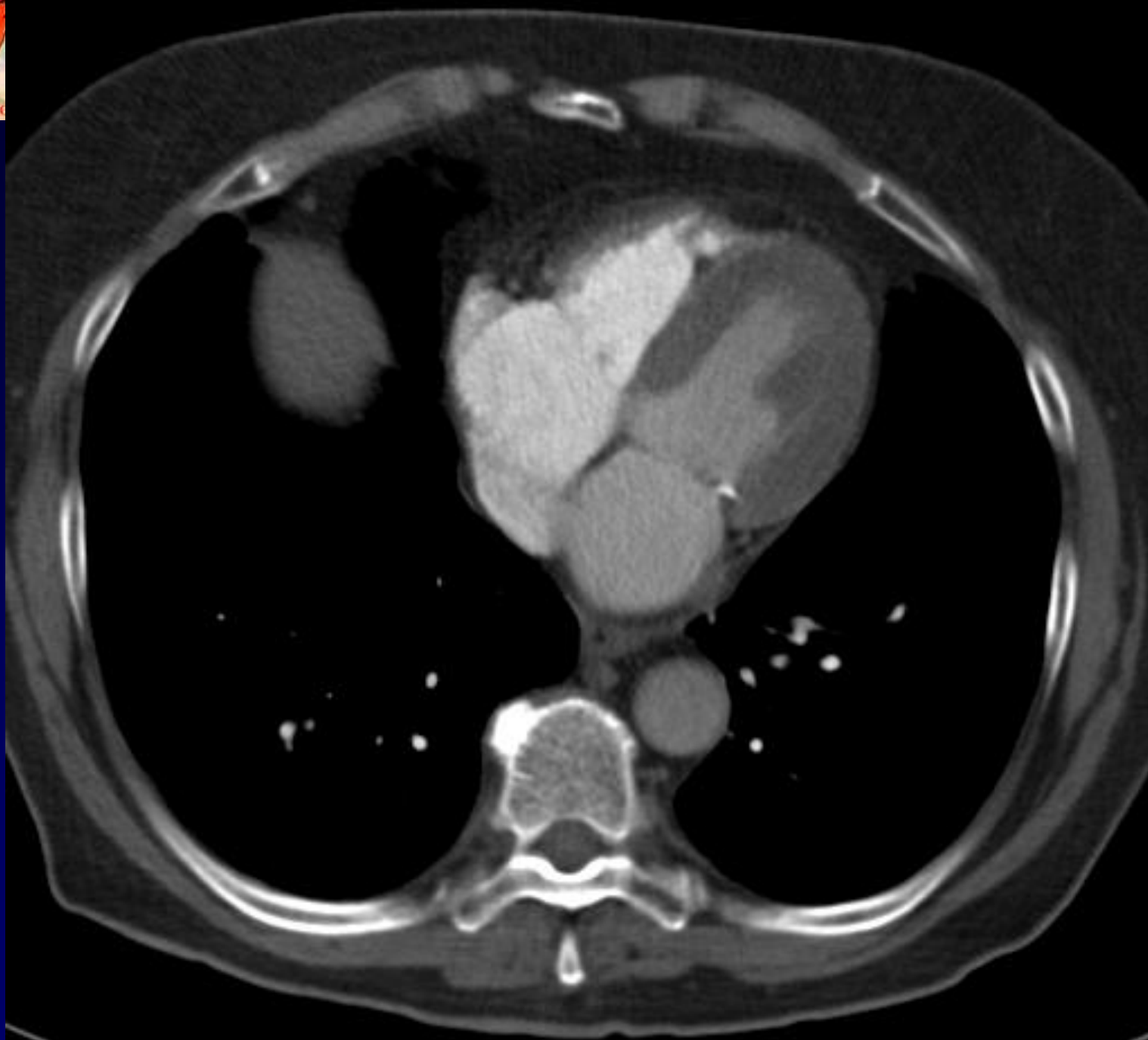

Diagnostic ?



Diagnostic

RETOUR VEINEUX ANORMAL PARTIEL
de la Veine pulmonaire supérieure gauche dans le
Tronc brachio céphalique veineux gauche.







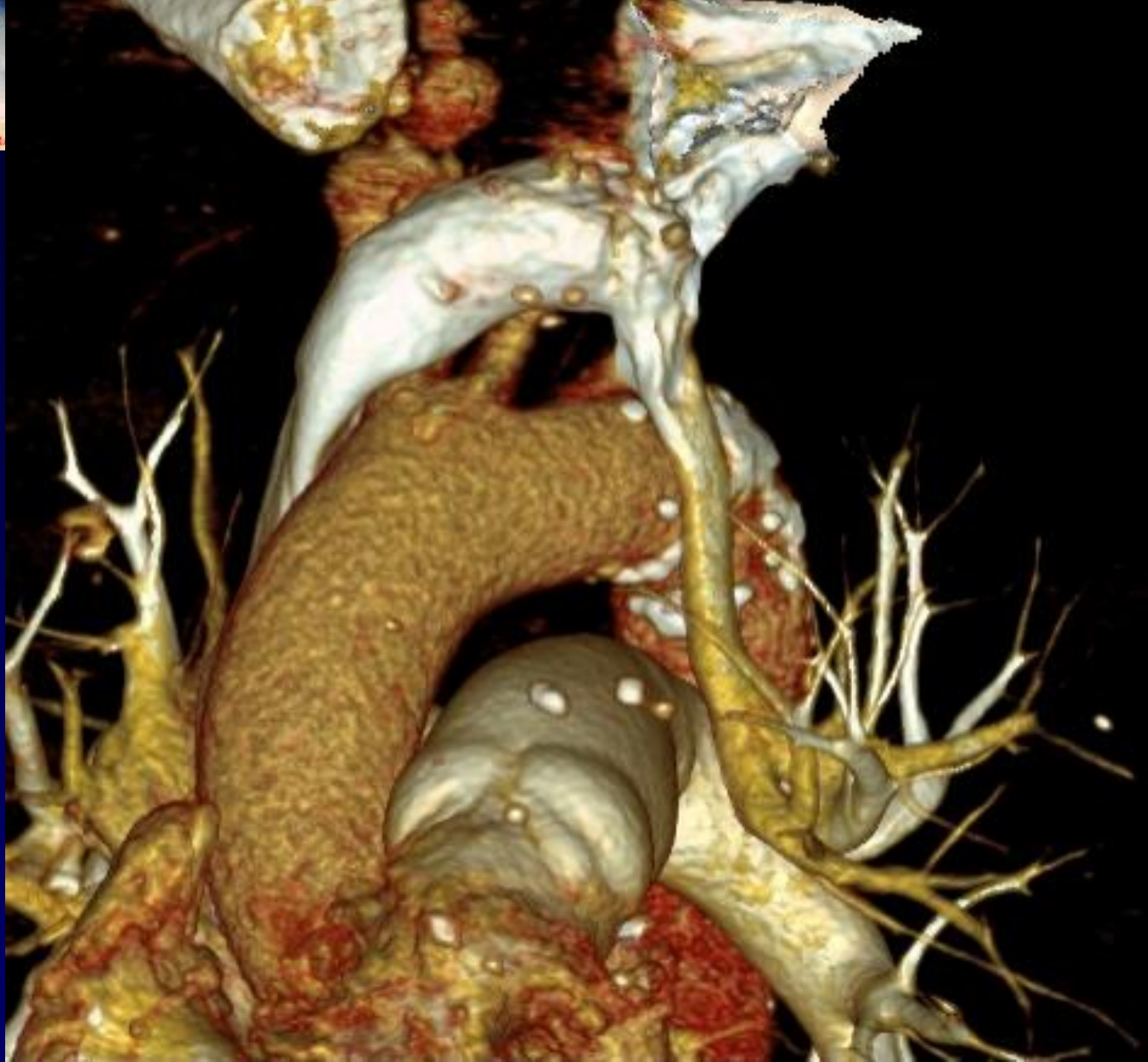

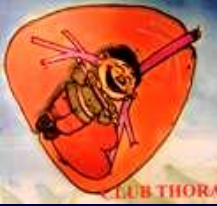

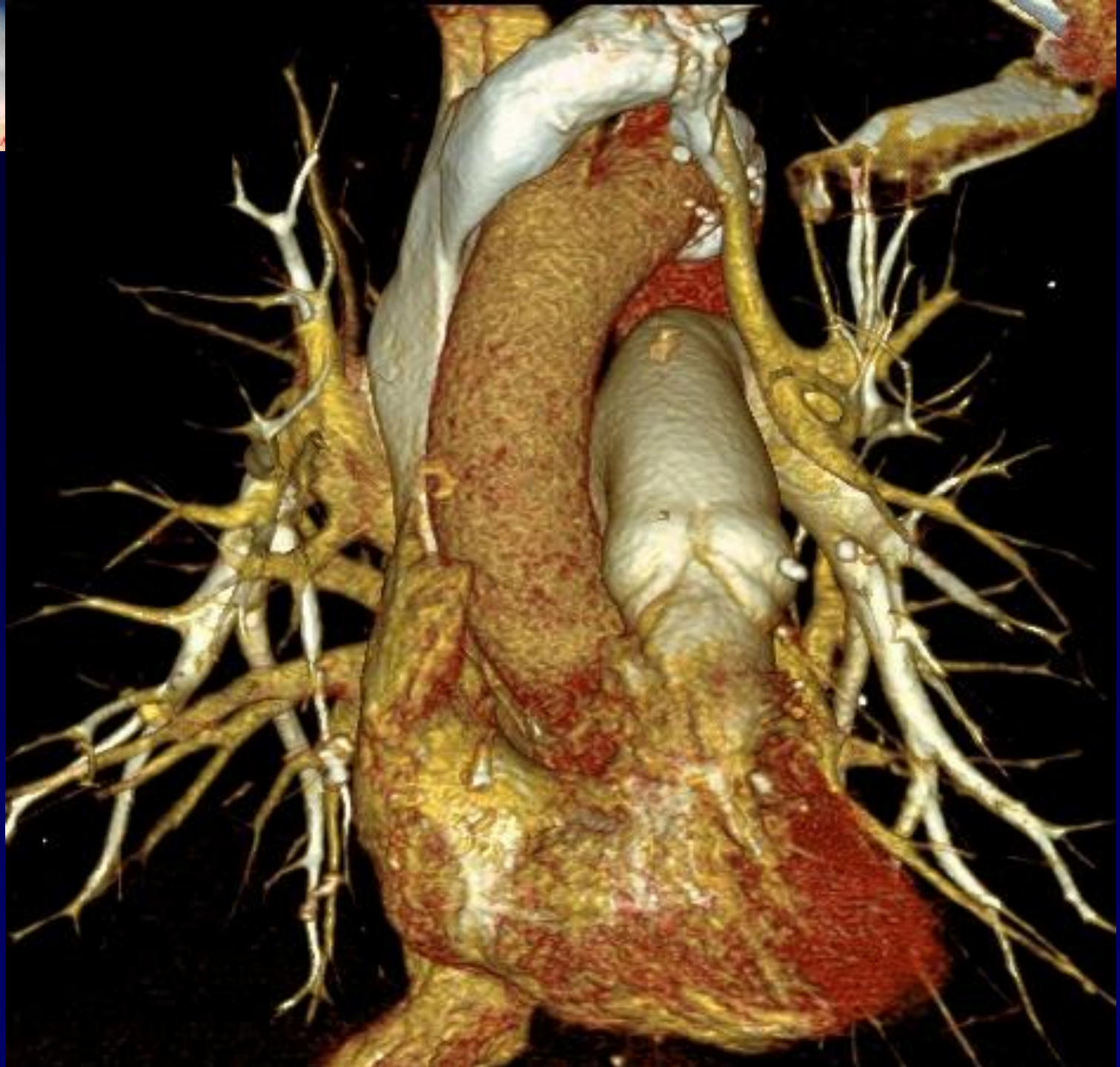

Evolution-Discussion-Point fort

Révélation tardive car partiel

Longtemps asymptomatique

RVPAP VPSG → TBCV G le plus fréquent



Références

A.Khalil, MF Carette

Malformations congénitales du système artériel et veineux pulmonaire.

In Imagerie thoracique de l'adulte. MASSON Paris 2003. pp85-99